



childhelpinghand.org

अखिल भारतीय आयुर्विज्ञान संस्थान, नई दिल्ली-110029

ALL INDIA INSTITUTE OF MEDICAL SCIENCES, NEW DELHI-110029

Initial all orders Cancel by crossing through and initialing Rewrite all orders when turning over and after major operations. Sister should sign in the column provided when the order is transferred to the treatment books.

ने Anant Jindal उम्र 10Y/M. लिंग M. वैवाहिक स्थिति Marital Status यू.एच.आई.डी. नं. UHID No. 106745821 धर्म/Religion

स/Service वार्ड/Ward बेड/Bed व्यवसाय/Occupation

Date Order Date Cancellation Doctor's orders with signature The sister's signature with date

8/3/25.

C/SIB SR/MO

Case of IMFT Bladder (ALK ⊕)

On OMT (Wysolone + Celecoxib + Endoxan).

childhelpinghand.org

P/w fever x 2 days

BP - 134/90 mmHg

PR - 140/min.

SpO₂ - 99% on RA.

Chest - Clear.

15 > 10K < 1.6L.
7K

ent referred from
dr Sx OPD
↓
Pedr Sx review.

- CXR PA.

- Urine C/S.

- S.E/KFT/LFT.

- BP monitoring.

SR/MO.
Prasun.

Adv: - Continue Prednisolone 20 mg qd.

- Dengue NSI

- Blood C/S

- Inj. PCM 500 mg

iv.
P.Sos.

अखिल भारतीय आयुर्विज्ञान संस्थान, नई दिल्ली-110029
 ALL INDIA INSTITUTE OF MEDICAL SCIENCES, NEW DELHI-110029

नाम **Anant Jindal** उम्र **11y** लिंग **M** वैवाहिक स्थिति
 Name Age Sex Marital Status
 सेवा **Ward** बेड **Occupation**
 Service Ward Bed Occupation

1067452
 धर्म
 Religion

ALL INJECTIONS TO BE INITIALED BY PERSON ADMINISTERING

Date & Time	Medication & Treatment	Diet	Observation by the Nurse
28/3/25			
11pm	I.P.P.H. 4gm in 100ml NS IV & TDS		
11:45pm	I.P.M 500mg I/V 500		

childhelpinghand.org

10pm pt. hemodynamically stable
 No Active complaint
 SpO2 = 99% On KA
 HR = 87/min

अखिल भारतीय
 All India Institute
 रिकॉर्डिंग सि.ली. से
 entries to be made in ml
 TIME
 PREVIOUS
 DAY TIME
 8 AM
 9



आ. सं. अस्पताल / A.I.I.M.S. HOSPITAL

उपचार-35-बहिरंग रोगी विभाग / Out Patient Department



बाल स्वास्थ्य विभाग

UHID: 100745021

कमरा / Room
G-31

Queue / संख्या
F53

Unit-I, Paediatric Surgery
OPD.

डा. संदीप अग्रवाल
Dr. Sandeep Agarwala
Paed Surgery O.P.D.
(शुक्रवार) Friday

वे.वि. पंजीकृत सं. / O.P.D. Regn. No.

ANANT JINDAL

S/O ANAND JINDAL
11Y 10M 4D / M (पुरुष)

H NO 642 K BEGUMABAD, MODNAGAR,
DIST GHAZIABAD, UTTAR PRADESH, INDIA
Ph: 7248845248 General Rs 0

Follow Up Patient

शुक्र FRI



Reporting: 09:47:53
28/03/2025

आयु
Age

पता / Address

निदान / Diagnosis

Bladder IMFI

दिनांक / Date

उपचार / Treatment

11/3/25 28/3/25

- H/o fever - Lday (Spike 101-20F)
with headache - Lday.

- H/o rash of facies over Bl cheek
and nose.

childhelpinghand.org

- CT date pending.

OK :- Reddish/Erythematous Rash over
malar region including nasal bridge.
- No sinus tenderness.

CDW Dr. S. Agarwala

- Review + Dr. Samreen Bakshi in IRCH

Room 38

Change Foley

dishus

CLEAN AND GREEN AIIMS / एम्स का यही संकल्प, स्वच्छता से काया कल्प
अंगदान - जीवन का बहुमूल्य उपहार / ORGAN DONATION - A GIFT OF LIFE
O.R.B.O., AIIMS, 26588360, 26593444, www.orbo.org Helpline - 1060 (24 hrs service)



प्रधानमंत्री जन आरोग्य योजना
(pmjay.gov.in)



meraaspatal.nhp.gov.in



अस्पताल/A.I.I.M.S. HOSPITAL
पुष्प बहिरम रोमी विभाग / Out Patient Department
Third Floor, Room No. 106



अस्पताल के अन्दर धूम्रपान मना है। SMOKING IS PROHIBITED IN HOSPITAL PREMISES

डा. संदीप अग्रवाल
Dr. Sandeep Agrawal
Paed Surgery O.P.D.
(शुक्रवार) Friday

106745821 पंजीकृत सं/O.P.D. Regn. No.

आगत नाम/Registration

UHD: 106745821
Dept No: 2023022002863

कक्षा/Room

G-31

Paediatric Surgery OPD

Queue No: F36

08/09/2023

ANANT JINDAL

10Y 3M 15D / M (सूत्र)

S/O ANAND JINDAL

Add: H NO 642 K BEGUMABAD

MADINAGAR DIST GHAZIABAD UTTAR

PRATECH IN/18

Mob: 7248845248

Follow Up

Gender: M

Reporting 8:00

AM 9:00 AM



MPS-131023047 106745821



ANANT JINDAL

निदान/Diagnosis

Inflammatory Myofibroblastic tumor.

दिनांक/Date

उपचार/Treatment

2 40-60 pairs ours (2 PN)

Prev:

Plan:

- seg. weight loss, site.

- Diop. Alk

or.

(on 11/10/23).

- 30 Blood donation (20 L)

- 10 PRBC transfused.

- Dietary rehabilitation.

- Fund for Crizotinib after Alk report.

childhelpinghand.org

Appointment on: 08/09/23
Dept/Clinic: Paediatric Surgery

Room (33)

Discharge (done) 10/9/23

Signature: Dr. Sandeep Agrawal

Currently,

- B/L PCN functional.

- daily output ~500 ml from each side.

Patient is on: [08/09/23].

L. Tab. Wyssolone, 20mg A.M.

Tab. Celecoxib 100mg B.D.

Cap VP-16 50mg OD - 3week



CLEAN AND GREEN AIIMS / एम्स का यही संकल्प, स्वच्छता से काया कल्प

अंगदान-जीवन का बहुमूल्य उपहार / ORGAN DONATION - A GIFT OF LIFE

O.R.B.O., AIIMS, 26588360, 26593444, www.orbo.org Helpline - 1060 (24 hrs service)



My Hospital
meraaspatal.nhp.gov.in



Department of Nuclear Medicine and PET-CT
All India Institute of Medical Sciences
New Delhi, India

Patient Name: ANANT JINDAL		Age/Sex: 10Y/M
Study ID: RDS-48-35124-24	UHID: 106745821	Date: 23-04-2024

Indication: K/c/o IMT bladder

^{99m}Tc-LLEC RENAL DYNAMIC SCAN

Findings:

Overall background activity appears elevated. Adv. GFR correlation.

Left kidney:

- Appears hydroureteronephrotic.
- Shows preserved perfusion and parenchymal radiotracer uptake with non obstructive clearance.

Right kidney:

- Appears hydroureteronephrotic.
- Shows mildly impaired perfusion and parenchymal radiotracer uptake with delayed clearance.

Differential function:

Left kidney	Right kidney
64%	36%

Impression:

- Hydroureteronephrotic left kidney with preserved function and non obstructive clearance.
- Hydroureteronephrotic right kidney with mildly impaired function and delayed clearance.

[Signature]

Consultant



Department Of Pathology
All India Institute Of Medical Sciences
Delhi

Tel: +91-11-26588500/26588700; Fax: +91-11-26588500/26588700

Patient Name: **Anant Jindal**

F/H Name: **Anand Jindal**

Age/Sex: **10 Y/Male**

Clinic/Dept/Unit: **Paediatric Surgery/Unit 1**

Reg Date: **25-07-2023**

Acc. No: **2335295**

Hosp. Reg. No.: **106745821**

UHID No.: **---**

Consultant Incharge: **Dr. S. Agarwala**

Reporting Date: **25-08-2023**

Histopathology Report

Report Findings:

Bladder biopsy shows a spindle cell lesion with abundant stroma showing focal myxoid change and rich vasculature. Tumor is entrapping the surrounding fat however there are no areas of necrosis. There is mild pleomorphism with Ki67 labelling index of approximately 1-2%. Tumor cells are immunopositive for SMA, desmin while negative for myogenin, myoD1, SMMHC, Muc4, AR, PR. Based on above morphology and immunohistochemical features, possibility of a fibroblastic myofibroblastic tumor is suggested.

Kindly discuss the case with the undersigned.

Reporting Incharge: **Dr. Lavleen Singh**

Reporting SR: **Dr. Yashika Maheshwari**

Verify By: **Dr. Yashika Maheshwari**



अ. भा. आ. स. अस्पताल / A.I.I.M.S. HOSPITAL
बहिरंग रोगी विभाग / Out Patient Department
अस्पताल के अन्दर धूम्रपान मना है। / SMOKING IS PROHIBITED IN HOSPITAL PREMISES



उपचार विभाग

UHID: 108745821
ABMA: 0

Dept No.: 20230220002883

कक्षा / Room

Q-31

Paediatric Surgery OPD

रो. वि. पंजीकृत सं. / O.P.D. Regn. No.

OPR-6

वर्ग

FRI
10/01/2025

Queue: F39



Reporting: 10:37:27

आयु
Age

पता / Address

ANANT JINDAL

SIOANAND JINDAL

111 PM 170 / म (मृत)
Add: H NO 842 K BEGMABAD MOONAGAR DIST
SHABAD JYTAH PRADESH INDIA
Mob: 7248845248 Follow Up Patient General 0

निदान / Diagnosis

f/Ulclo Bladder IMFI E BIL

दिनांक / Date

उपचार / Treatment

H/DUN.

37

u51/2

- on PUC

- asymptomatic

- on ONT,

childhelpinghand.org

- asymptomatic

- 3/2/25 - for flu (↓) Sameer
Bakshi sir

° no dysuria / constipation

° on CAP - Augmentin

Adv: cld/w mof. s Agamde: -

R.no 38 - to change PUC

- R/o 31/1/25 - (↓) PUC OPD / Dr S. Agamde

- Continue med once flu



प्रत्यक्ष जन आरोग्य पोर्टल
(janjay.gov.in)

CLEAN AND GREEN AIIMS / एम्स का यही संकल्प, स्वच्छता से काया कल्प
अंगदान - जीवन का बहुमूल्य उपहार / ORGAN DONATION - A GIFT OF LIFE
O.R.B.O., AIIMS, 26588360, 26593444, www.orbo.org Helpline - 1060 (24 hrs service)



meraaspatal.nhp.gov.in

DEPARTMENT OF RADIO-DIAGNOSIS
All India Institute of Medical Sciences (AIIMS)
Ansari Nagar, New Delhi - 110029

Patient Name: ANANT JINDAL	Sex: M	Age: 10Y
Patient ID: 106745821	Report state: Signed-off	
OPD/Ward: New private ward/WARD		
EXAMINATION DESCRIPTION: CECT CHEST	PERFORMED ON: 03.06.2023 17:00	CR No.:

Radiological question:

Bladder mass under evaluation ? RMS

CECT chest for mets workup

Report

CECT Chest

Bilateral lungs are normal. No metastatic nodule seen. A tiny nodule of size 3mm is seen in laterobasal segment of RLL, likely fibrotic.

Heart and mediastinal vessels are normal.

No significant mediastinal or axillary adenopathy.

No pleural or pericardial effusion.

Tracheobronchial tree is normal.

Scanned abdomen shows calcified granuloma in segment VI.

Note made of b/l moderate hydronephrosis with a calcified nodule in segment 6 of liver.

childhelpinghand.org

Impression

K/o RMS. Urinary bladder with current scan showing a tiny nodule of size in laterobasal segment of RLL, likely fibrotic.

Report Signed Date/Time:

2023.06.04 13:22

Dr. Gurneet Singh

Dr. Ankita Aggarwal
Consultant

AIIMS - DEPTT OF EMERGENCY MEDICINE

ANANT
Male

Last Name: JINDAL
Age: 10Year(s)

Patient ID: 106745821
Date of Analysis: 28-03-2025 13:35

Para.	Result	Unit
1 WBC	10.42	10 ⁹ /L
2 Neu#	7.03	10 ⁹ /L
3 Lym#	2.22	10 ⁹ /L
4 Mon#	1.14	10 ⁹ /L
5 Eos#	0.01	10 ⁹ /L
6 Bas#	0.02	10 ⁹ /L
7 IMG#	0.20	10 ⁹ /L
8 Neu%	67.5	%
9 Lym%	21.3	%
10 Mon%	10.9	%
11 Eos%	0.1	%
12 Bas%	0.2	%
13 IMG%	1.9	%
14 RBC	4.74	10 ¹² /L
15 HGB	15.0	g/dL
16 HCT	48.0	%
17 MCV	101.2	fL
18 MCH	31.7	pg
19 MCHC	313	g/L
20 RDW-CV	12.9	%
21 RDW-SD	48.9	fL
22 PLT	168	10 ⁹ /L
23 MPV	11.5	fL
24 PDW	16.5	fL
25 PCT	0.188	%
26 P-LCC	58	10 ⁹ /L
27 P-LCR	35.4	%
28 NRBC#	0.000	10 ⁹ /L
29 NRBC%	0.00	/100WBC

2

DEPARTMENT OF PEDIATRIC SURGERY
ALL INDIA INSTITUTE OF MEDICAL SCIENCES
NEW DELHI-110029
DISCHARGE SUMMARY

ADMISSION SR	Dr. Chandramouli	MANAGING SR	Dr. Monika
CONSULTANT	Prof S Agarwala	FOLLOW UP VISIT	Follow up in PS OPD On Friday (24/5/24) after prior appointment

DATE: 3/5/24

SIGNATURE:

INVESTIGATIONS

BLOOD/SERUM

Date	1/5/24
Hb (g%)	9.3
TLC (/cmm)	18050
PI (/cmm)	818k
BU/Se Cr	79/0.7
Na/K	136/5.2

Investigations	Findings
DIRC PETCT (15/4/24)	Thickening of the postwall of the bladder. Soft tissue decreased in size.
MRU (DIRC) (17/4/24)	UB - Irregular, Multiple calculi, diverticulae. Wall - Thickened with B/L HDUN. Rt PCS with echogenic debris ? Chronic cystitis B/L Paraureteric diverticulum/ Calculi
HPE (2335295) 25/5/23	Fibroblasts/ Myofibroblastic tumor , ALK +
RDS (23/4/24)	LK - 64%, NOC , HDUN RK - 36%, Impaired function, HDUN, Delayed clearance
GFR (17/11/23)	63

Early date please

विकिरण नैदानिक विभाग
अ०भा०आ०सं०, नई दिल्ली-110029
DEPARTMENT OF RADIODIAGNOSIS
A.I.I.M.S., NEW DELHI - 110029



Dr Ram Sharan Pandey
MCh SR Paediatric Surgeon
AIIMS New Delhi
DMC-106215

ULTRASOUND/COMPUTED TOMOGRAPHY REQUISITION FORM

Name : Anant Jindal Age / Sex : 10y / m Ref. Deptt. / Unit : Reddy Date : 26/5/23
Indoor (Bed No.) / Outdoor / Casualty : (Circled) OPD No. / UHID No. : 10674584 LMP :

Examination Required :

Ultrasound Doppler (Arterial / Venous) Interventional Procedure

CECT - Chest + Abdo + Pelvis HRCT Dual Phase CT CT Angiography

Clinical History and Examination :

childhelpinghand.org
fulc of bladder mass under
evaluation

Clinical / Working Diagnosis :

Any Previous Studies (Please provide No. if available) :

Blood Urea / Serum Creatinine (for CT patients only) :

Any h/o allergy or asthma :

Signature of Referring Physician / Date : Dr Ram Sharan Pandey

Consent :

I hereby given consent for the performance of any diagnostic or therapeutic radiological procedure with or without the use of contrast injection and / or sedation. The associated complications and risks have been explained to me.



Dr Ram Sharan Pandey
MCh SR Paediatric Surgeon
AIIMS New Delhi
DMC-106215

Signature of Patient / Date : _____

US / CT Number :

No. of Films used :

Signature of Radiographer / Date :



Department Of Pathology
All India Institute Of Medical Sciences
Delhi

Tel: +91-11-26588500/26588700; Fax: +91-11-26588500/26588700

Patient Name:	Anant Jindal	Acc. No:	2335295
F/H Name:	Anand Jindal	Hosp. Reg. No.:	106745821
Age/Sex:	10 Y/Male	UHID No.:	---
Clinic/Dept/Unit:	Paediatric Surgery/Unit 1	Consultant Incharge:	Dr. S. Agarwala
Reg Date:	25-07-2023	Reporting Date:	25-08-2023

Histopathology Report

Report Findings:

Bladder biopsy shows a spindle cell lesion with abundant stroma showing focal myxoid change and rich vasculature. Tumor is entrapping the surrounding fat however there are no areas of necrosis. There is mild pleomorphism with Ki67 labelling index of approximately 1-2%. Tumor cells are immunopositive for SMA, desmin while negative for myogenin, myoD1, SMMHC, Muc4, AR, PR. Based on above morphology and immunohistochemical features, possibility of a fibroblastic myofibroblastic tumor is suggested.

Kindly discuss the case with the undersigned.

Reporting Incharge: Dr. Lavleen Singh	childhelpinghand.org	Reporting SR: Dr. Yashika Maheshwari
		Verify By: Dr. Yashika Maheshwari



अखिल भारतीय आयुर्विज्ञान संस्थान, नई दिल्ली-110029
ALL INDIA INSTITUTE OF MEDICAL SCIENCES, NEW DELHI -110029
आपातकालीन विभाग
(DEPT. OF EMERGENCY MEDICINE)

(REVISIT)



UHID No:106745821

आपातकालीन नं. (Emergency No): 2025/030/0033761

दिनांक DATE: 28/03/2025

समय TIME: 12:00:31 PM

NON-MLC

नाम NAME: MR. ANANT JINDAL

आयु AGE: 11 years 10 months 4 days लिंग /SEX: M

S/O: ANAND JINDAL

पता ADDRESS: मकान संख्या H.NO: H NO 642 K BEGMABAD
शहर/प्रखंड CITY/BLOCK: DIST GHAZIABAD
राज्य STATE: UTTAR PRADESH
मोबाइल MOBILE NO: 7248845248

गली / मुहल्ला STREET/MOH: MODINAGAR

पिन PIN:

दफाफ सं. PHONE NO:

स्थान Location:

Paediatrics Emergency

Criticality: Red / Yellow / Green

द्वारा BROUGHT BY: Relative: FATHER

Triage: Responsive/ Unresponsive HR /min BP 134/45 mmHg RR 22 /min SpO2 98. %

Shifted to Paeds/ Main/ New Emergency

Presenting Complaints

5/10 1 PM T → on Mygrol 2000
clear.
Endem 5000.
C/O been 2 weeks with x 1 ch
⇒ No cough/fever

Primary Assessment (ABCDE): Assessment Pentagon

Airway	childhelpinghand.org Circulation	Disability
Open & stable: Yes/No If No.....	HR: 140/min	GCS: 15/15
Breathing: RR: 22/min Efforts: Normal/Poor/increased	CFT: 3 secs.	Pupil size: /min
Auscultation:	BP: 134/45 mmHg	Pupillary Reactions:
Air entry: Normal/poor/Differential	Peripheral pulse: Poor/Good	Motor activity: Normal & Symmetrical/ Asymmetrical/ Posturing/Flaccidity/Seizure
Added sounds: None/Stridor/Wheeze/Crackles	Central pulse: Poor/Good	Blood Sugar:mg/dl
SpO2 on Room air:	Skin temp: Warm/cool	Exposure:
	Others	Temp:
		Colour: Normal/pallor/cyanosis/ mottled
		Any other skin lesions:

Diagnosis

ILs. CBC/SE/KFT/LFT
CRP/Blood c/s
URM/uric c/s
uric dip

Medical oncology

Now/2024 → 19/0.22
5/10 1 PM T → been (can feel) on immunosuppressant
beetle
3/10
2/10
2/10
3/10
Tab Piptay 4g in 1000 US 1.0 QID
Tab Prednisolone 20mg OD.
3/10 3/10 Endem 2 sube redic sugar
4/10 Tab. Ambocipin 500 Stat (P.T.O)



अस्यताल / A.I.I.M.S. HOSPITAL
 बाह्य रोग विभाग / Out Patient Department
 धूम्रपान के अन्दर प्रवेश करना है। / SMOKING IS PROHIBITED IN HOSPITAL PREMISES



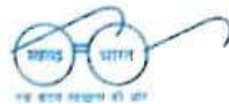

UMID: 106745821
 ABMA: 0
 Dept No: 20230220002863

Paediatric Surgery OPD

डा. संदीप अग्रवाल OPR-6
 Dr. Sandeep Agarwala
 Paed Surgery O.P.D.
 पंजीकृत संख्या / O.P.D. Regn. No.

ANANT JINDAL

S OANAND JINDAL

10/11/22 / 10/11/22
 App - H NO 842 K BEGUMABAD, MODINAGAR DIST
 GHAZIABAD, UTTAR PRADESH, INDIA
 Mob: 7248845248 Follow Up Patient, General 0

दृष्ट

FRI
 26/04/2024
 Queue: F7E



Reporting: 10:50:12

आयु
 Age

पता / Address

निदान / Diagnosis

दिनांक / Date

उपचार / Treatment

DIRC 24/4/24

(57)



2514

childhelpinghand.org

MRU →

UB irregular
 multiple diverticuli
 colonic

Appointment on 1/5/24
 for Dr. Anjan Kumar
 Wednesday

UB wall irregularly thickened / gross HADN s/p

(R)PCS: echogenic debris

diffuse UB wall thickening
 ? chronic cystitis

Dr. Anjan Kumar
 Wednesday place

BL paramedian diverticuli

PLC → ? BL DJS / ureteral stones



CLEAN AND GREEN AIIMS / एम्स का यही संकल्प, स्वच्छता से काया कल्प
 अंगदान-जीवन का बहुमूल्य उपहार / ORGAN DONATION - A GIFT OF LIFE
 O.R.B.O., AIIMS, 26588360, 26593444, www.orbo.org Helpline - 1060 (24 hrs service)





LABORATORY ONCOLOGY UNIT. Dr. B.R.A. IRCH, AIIMS, NEW DELHI JHAJJAR

DR. B.R.A. IRCH, AIIMS, NEW DELHI

IRCH No. 303127

Clinic Paediatric Medical Oncology Clinic

Dept. MEDICAL ONCOLOGY
General

नाम

Name ANANT JINDAL

S/O- ANAND JINDAL

Phone No. 7248845248

Address H NO 642 K BEGMABAD MODINAGAR DIST GHAZIABAD
UTTAR PRADESH, INDIA

Reg. Date-18/11/2024

Clinic No. 2023/6897



UHID-106745821

Sex/Age M/11Y

Room Board Room (Shift Afternoon)

or Investigations

- Clinical Diagnosis
- Clinical Details:

- Payment Status:
Paying

EHS (No.)

Exempted by (Sign & Stamp)

Parameters	Parameters	Parameters	Parameters
CBC+DLC	Amylase	FSH	CSF Chloride
CBC+DLC+ Reticulocyte	Lipase	LH	CSF Glucose
PT	Magnesium	Estradiol	CSF Protein
INR	Cholesterol	Progesterone	Peritoneal or Pleural or Drain or Other Fluid: Albumin
APTT	Triglyceride	Cortisol	Peritoneal or Pleural or Drain or Other Fluid: Creatinine
TT	VLDL	Vitamin D	Peritoneal or Pleural or Drain or Other Fluid: Glucose
D Dimer	LDL	Testosterone	Peritoneal or Pleural or Drain or Other Fluid: LDH
Fibrinogen	HDL	Iron	Peritoneal or Pleural or Drain or Other Fluid: Lipase
Glucose R	IgG	Transferrin	Peritoneal or Pleural or Drain or Other Fluid: Total Protein
Glucose F	IgA	Ferritin	Peritoneal or Pleural or Drain or Other Fluid: Triglyceride
Glucose PP	IgM	IFN- γ	Peritoneal or Pleural or Drain or Other Fluid: Urea
GTT-50g Glucose	LDH	Vitamin B12	Peritoneal/Pleural/Drain/Other Fluid: Amylase
GTT-75g Glucose	CRP	Folate	Urine Protein
GTT-100g Glucose	IL-6	Homocysteine	Urine Glucose
Urea	HCV	Troponin	Urine Urea
Creatinine	CHIV	CKNAC	Urine Creatinine
Uric Acid	HBsAg	CK MB	Urine Uric acid
Calcium	Anti HAV (Total)	AFP	Requesting Doctor   Name : Department : Sign : Seal :
Phosphorus	Anti HAV (IgM)	CA125 (Rs.500/-)	
Sodium	HBc IgM	CA19.9	
Potassium	HBc Total	CEA	
Chloride	HBcAg	PSA	
Total Bilirubin	TSH	Free PSA	
Direct Bilirubin	FT3	β -HCG	
SGPT/ALT	FT4	HbA1c	
SGOT/AST	T3		
Total protein	T4		
Albumin	Prolactin		
Alkaline Phosphatase	PTH		
GGT	Procalcitonin (Rs.1350/-)		

Remarks:

અ૦ મા૦ આ૦ વિ૦ સં૦ અસ્પતાલ
A.I.I.M.S. HOSPITAL

PRESCRIPTION SLIP

Name :- ANANT JINDAL

UHID No. 106745621

Rx.

O.P.D./Ward

9/4/2025

MCB Daycare

for policy change.

Room 38

childhelpinghand.org

23/4/25

wed

to work

Bring complete

in. room

700

(Discharge Summary not shown)



आ. सं. अस्पताल / A.I.I.M.S. HOSPITAL
कमरा-35-बाहिरंग रोगी विभाग / Out Patient Department



रोगी जानकारी/Details

UHID: 106748821
ABHA: 0
Dept No.: 20230220002863

कमरा / Room

Q-31

Paediatric Surgery OPD

14

SMOKING IS PROHIBITED IN HOSPITAL PREMISES

डा. सदीप अग्रवाल
Dr. Sandeep Agarwala
Paed Surgery O.P.D.
(शुक्रवार) Friday
ब. र. वि. पंजीकृत सं. / O.P.D. Regn. No.

OPR-6

ANANT JINDAL

S/DANAND JINDAL

11Y 5M 15D / M/F
Add: H.NO 842 K BISMILAS, MOYNAGAR DIST
GHAZIABAD UTTAR PRADESH, INDIA
Mob: 7248845348 Follow Up Patient General S

FRU
08/11/2024
Queue: FSC



Reporting 10:08:41

लिंग Sex	आयु Age	पता / Address

निदान / Diagnosis

Bladder BMPT EB/L MNU

दिनांक / Date

उपचार / Treatment

43
[Signature]

- CRT therapy Med oncology
- B/L PCN - 6/6/23
- April 2024

Appointment on 22/11/24
for [Signature]
Dept./Clinic [Signature]

childhelpindia.org + Referred to [Signature]
- 2/12/24

[Signature]

↓
Lost to follow up

- Catheterized per urethra x since 4 months

Catheter
change

↓
38

PA - soft; non-tender; no masses palpable

Advice: Review in propd on 22/12/24 &
contrast enema report



आयुष्य के जय आरोग्य योद्धा
(ayush.gov.in)

CLEAN AND GREEN AIIMS / एम्स का यही संकल्प, स्वच्छता से काया कल्प
अंगदान - जीवन का बहुमूल्य उपहार / ORGAN DONATION - A GIFT OF LIFE
O.R.B.O., AIIMS, 26588360, 26593444, www.orbo.org Helpline - 1060 (24 hrs service)



meraaspatal.nhp.gov.in



clo Maddur / MFY
 E ALKIDON

currently catheterised
 per urethrally
 x 4 yrs.

(last changed 4 months
 back)

Cystoscopy

on chemo + Med suco.
 x 4 yrs.

Cystoscopy + pilled DT Hentap
 2/5/24 (AS/MO/1/24)

CECT
 23.4.25
 ARMED

R/L kidneys show
 - irregular outline
 - areas of
 cortical scarring

RK - 8.1cm
 LK - 9.2cm
 NO H/DON, no mass

UBS - mild diffuse wall
 thickening
 predominantly 7 and 8
 post. wall 8cm

no ef. fistulous communication
 to rectum

R/L ureters are seen c
 small calculi in @ ureters

R/L chronic
 pyelonephritis.

now presented to guide CECT

has pericatheter leak
 +
 without sensation @ now
 (earlier incontinence)
 ef urine leak per-
 rectally.

cd/w m. Gali
 dnyu

- catheter change
 to ~~front~~ to after Gali
- Review of PPT on
 16.5.25 at am
- RAC

बाल शल्यचिकित्सा .

UHID:108745821



Dept No: 20230220002863

ANANT JINDAL

कमरा / Room

8-31

Queue /
संख्या

F83

Unit-I, Paediatric Surgery
OPD

S/O ANAND JINDAL

11Y 11M 16D / M/(पुरुष)

शुक्र FRI

H NO 642 K BEGMABAD , MODINAGAR ,
DIST GHAZIABAD. UTTAR PRADESH.

Ph: 7248845248

General Rs. 0

Follow Up Patient

Reporting: 10:41:56

09/05/2025

46

childhelpinghand.org



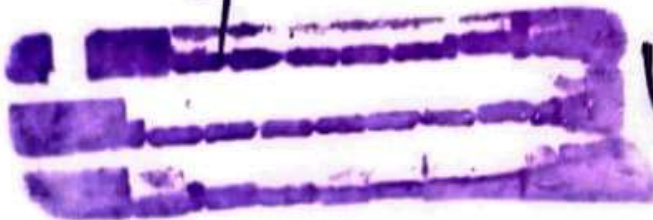

4965

Appointment on.....16.5.25.....
for.....
Dept./Clinic.....

Dr kidneys show

आगत बाध्यविकिता
 UHID: 108745821



Dept No: 20230220002863

ANANT JINDAL

S/O ANAND JINDAL
 11Y 10M 4D / M (पुरुष)

H.NO 842 K BEHABAD, MODNAGAR,
 DIST GHAZIABAD, UTTAR PRADESH, INDIA
 Ph: 7248845248 General Rs 0
 Follow Up Patient

कमरा / Room
 G31

Queue / संख्या
 F53

Unit-I Paediatric Surgery
 OPD

डा. संदीप अग्रवाल
 Dr. Sandeep Agarwala
 Paed Surgery O.P.D.
 (शुक्रवार) Friday
 वे. वि. पंजीकृत सं. / O.P.D. Regn. No.

आयु
 Age

पता / Address

दुक FR1



Reporting: 08 47 53
 28/03/2023

निदान / Diagnosis

Bladder IMFI

दिनांक / Date

11/3/23

उपचार / Treatment

- H/o fever - Lax (Aspike 101-29F)
 with headache - Lax.

- H/o rash of face over Bl cheek

childhelpinghand.org

Appointment on.....
 for.....
 Dept./Clinic.....

- CT date pending.

OE :- Reddish/Erythematous Rash over
 malar region including nasal bridge.
 - No sinus tenderness.

Room 58

Change Foley

CDW Dr. S. Agarwala

- Review + Dr. Samir Bakshi in IRCH

fauch
 Coramity - for fear/HIV

Chomai



dishus

CLEAN AND GREEN AIIMS / एम्स का यही संकल्प, स्वच्छता से काया कल्प
 अंगदान - जीवन का बहुमूल्य उपहार / ORGAN DONATION - A GIFT OF LIFE
 O.R.B.O., AIIMS, 26588360, 26593444, www.orbo.org Helpline - 1060 (24 hrs service)



maaspatil.rhp.gov.in

बाल शल्यचिकित्सा .

UHID:108745821



Dept No: 20230220002863

ANANT JINDAL

कमरा / Room

8-31

Queue /
संख्या

F83

Unit-I, Paediatric Surgery
OPD

S/O ANAND JINDAL

11Y 11M 16D / M/(पुरुष)

शुक्र FRI

H NO 642 K BEGMABAD , MODINAGAR ,
DIST GHAZIABAD. UTTAR PRADESH.

Ph: 7248845248

General Rs. 0

Follow Up Patient

Reporting: 10:41:56

09/05/2025

46

childhelpinghand.org



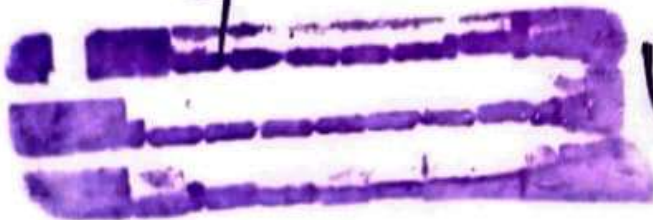

4965

Appointment on.....16.5.25.....
for.....
Dept./Clinic.....

Dr kidneys show

आगत बाध्यविकिता
 UHID: 108745821



Dept No: 20230220002863

ANANT JINDAL

S/O ANAND JINDAL
 11Y 10M 4D / M (पुरुष)

H.NO 842 K BEHABAD, MODNAGAR,
 DIST GHAZIABAD, UTTAR PRADESH, INDIA
 Ph: 7248845248 General Rs 0
 Follow Up Patient

कमरा / Room
 G31

Queue / संख्या
 F53

Unit-I Paediatric Surgery
 OPD

डा. संदीप अग्रवाल
 Dr. Sandeep Agarwala
 Paed Surgery O.P.D.
 (शुक्रवार) Friday
 वे. वि. पंजीकृत सं. / O.P.D. Regn. No.

आयु
 Age

पता / Address

दुक FR1



Reporting: 08 47 53
 28/03/2023

निदान / Diagnosis

Bladder IMFI

दिनांक / Date

11/3/23

उपचार / Treatment

- H/o fever - Lax (Aspike 101-29F)
 with headache - Lax.

- H/o rash of face over Bl cheek

childhelpinghand.org

Appointment on.....
 for.....
 Dept./Clinic.....

- CT date pending.

OE :- Reddish/Erythematous Rash over
 malar region including nasal bridge.
 - No sinus tenderness.

Room 58

Change Foley

CDW Dr. S. Agarwala

- Review + Dr. Samir Bakshi in IRCH

fauch
 Coramity - for fever/HIV

Chandra



dishus

CLEAN AND GREEN AIIMS / एम्स का यही संकल्प, स्वच्छता से काया कल्प
 अंगदान - जीवन का बहुमूल्य उपहार / ORGAN DONATION - A GIFT OF LIFE
 O.R.B.O., AIIMS, 26588360, 26593444, www.orbo.org Helpline - 1060 (24 hrs service)



metaaspatil.rhp.gov.in



clo Maddur / MFY
 E ALKIDON

currently catheterised
 per urethrally
 x 4 yrs.

(last changed 4 months
 back)

Cystoscopy

on chemo + Med suco.
 x 4 yrs.

Cystoscopy + piled DT Hentip
 2/5/24 (AS/MO/1/24)

CECT
 23.4.25
 ARMED

R/L kidneys show
 - irregular outline
 - areas of
 cortical scarring

RK - 8.1cm
 LK - 9.2cm
 NO H/DON, no mass

UBS - mild diffuse wall
 thickening
 predominantly 7 and 8
 post. wall 8cm

no ef. fistulous communication
 to rectum

R/L ureters are seen c
 small calculi in @ ureters

R/L chronic
 pyelonephritis.

now presented to guide CECT

has pericatheter leak
 +
 without sensation @ now
 (earlier incontinence)
 clo urine leak per-
 rectally.

clo/w m. Gali
 darya

- catheter change
 to ~~front~~ to after Gali
- Review of PPT on
 16.5.25 at am
- RAC



भारत सरकार

Government of India



अनंत जिंदल

Anant Jindal

जन्म तिथि/DOB: 05/12/2012

पुरुष/ MALE

childhelpinghand.org

9732 2270 2044

VID : 9137 8477 7945 2613

मेरा आधार, मेरी पहचान

